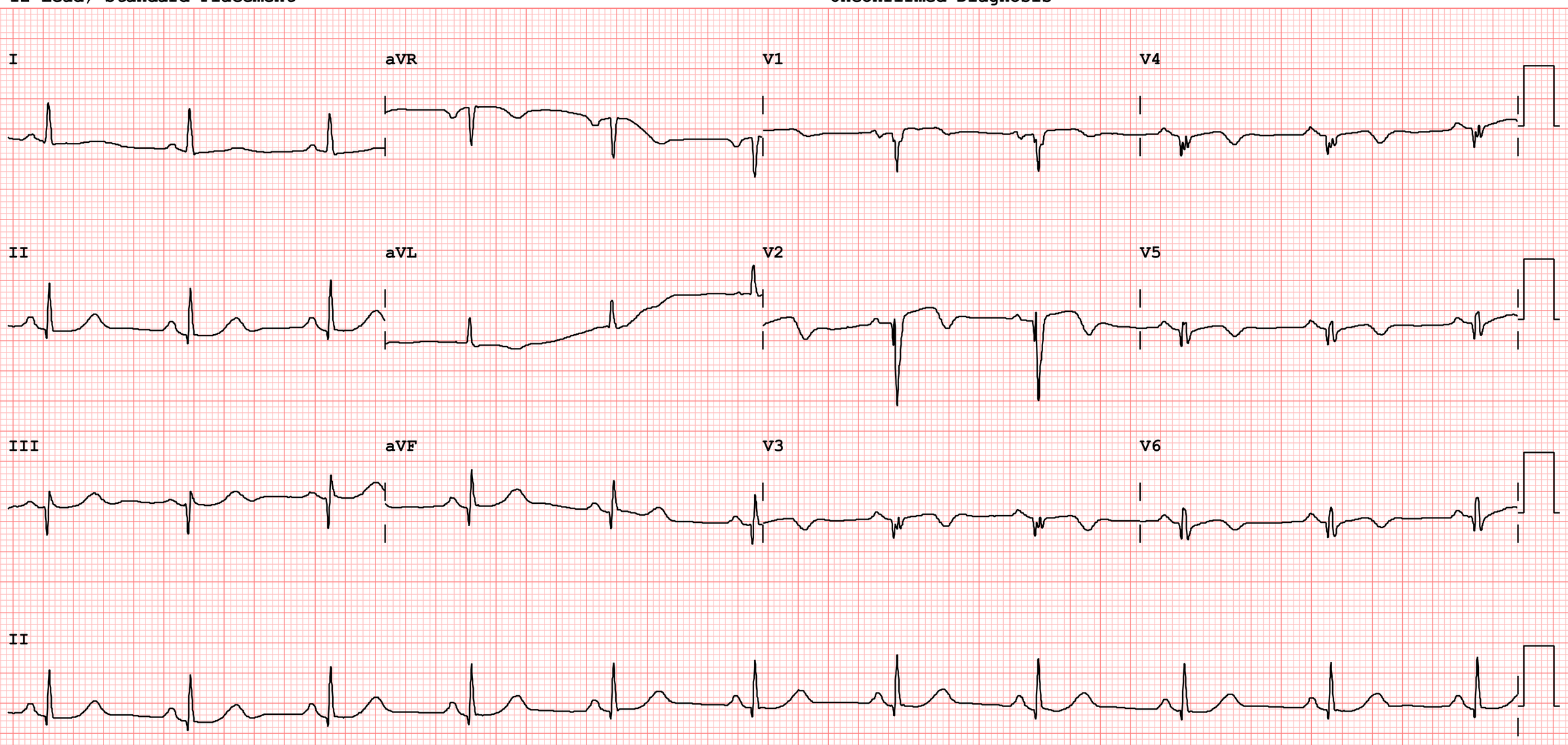
KOMMIDI SHANKARREDDY 18/11/2022 09:55:00

63 Years Male SRINIVASA HEART CENTRE,HNK,WGL.

Rate	64	. SINUS RHYTHM.....normal P axis, V-rate 50- 99
RR	938	. INFERIOR INFARCT, OLD.....Q >35mS, II III aVF
PR	144	. ANTEROLATERAL INFARCT, AGE INDETERMINATE.....Q >35mS, flat/neg T, V3-V6,I,aVL
QRSD	99	. BASELINE WANDER IN LEAD(S) I,III,aVR,aVL
QT	458	
QTcB	473	
QTcF	468	
--AXIS--		
P	58	
QRS	32	
T	67	

- ABNORMAL ECG -

12 Lead; Standard Placement Unconfirmed Diagnosis



Device: Speed: 25 mm/sec Limb: 10 mm/mV Chest: 10.0 mm/mV F 60~ 0.15-150 Hz 100B CL P?